

Case for diagnosis. Atypical genital lesion*

José Carlos Gomes Sardinha¹
Antonio Pedro Mendes Schettini³

Mauro Cunha Ramos²
Sinesio Talhari¹

DOI: <http://dx.doi.org/10.1590/abd1806-4841.20186969>

CASE REPORT

A 37-year-old patient with a painless genital lesion for 60 days. Long-term partner for many years, he reported casual unprotected sexual intercourse about four months ago. On dermatological examination, elongated, raised, shiny lesion with a cartilaginous consistency, partially surrounding sulcus was observed (Figure 1). Also detected a bilateral, firm and mobile inguinal lymphadenopathy. Serological investigation showed positive FTA-Abs and VDRL 1:32. Doppler revealed absence of thrombosis of the dorsal vein of

the penis (Figure 2) or of the corpora cavernosa, describing the lesion as solid and avascular. On the histology stained by Hematoxylin & eosin (HE10x), hyperkeratosis and irregular acanthosis of the epidermis can be seen, along with edematous superficial and deep vessels, surrounded by a dense inflammatory reaction of lymphocytes, plasma cells and epithelioid cells (Figure 3).



FIGURE 1: Elongated, raised, shiny lesion, with cartilaginous consistency, partially surrounded the coronal sulcus

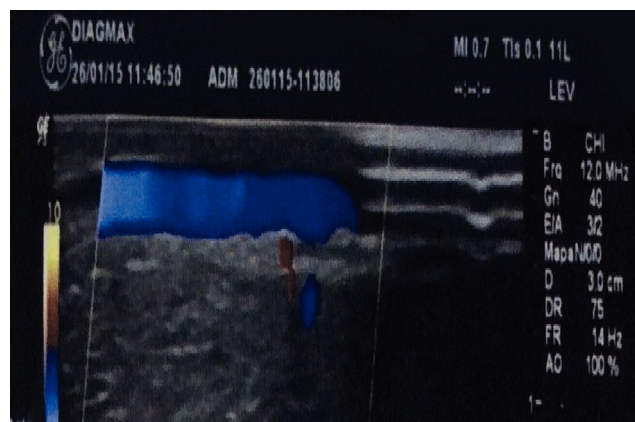

FIGURE 2: Doppler did not show thrombosis of the dorsal vein of the penis or corpora cavernosa

Received on 08.02.2017.

Approved by the Advisory Board and accepted for publication on 19.05.2017.

* Study conducted at Fundação Alfredo da Matta (FUAM) - Manaus (AM), Brazil.

Financial support: None.

Conflict of interest: None.

¹ Service of Sexually Transmitted Infection - Fundação Alfredo da Matta (FUAM) - Manaus (AM), Brazil.

² Service of Dermatology - Secretaria Municipal de Saúde de Porto Alegre - Porto Alegre (RS), Brazil.

³ Service of Dermatopathology - Fundação Alfredo da Matta (FUAM) - Manaus (AM), Brazil.

MAILING ADDRESS:

JOSÉ CARLOS GOMES SARDINHA

E-mail: josecarlossardinha@gmail.com

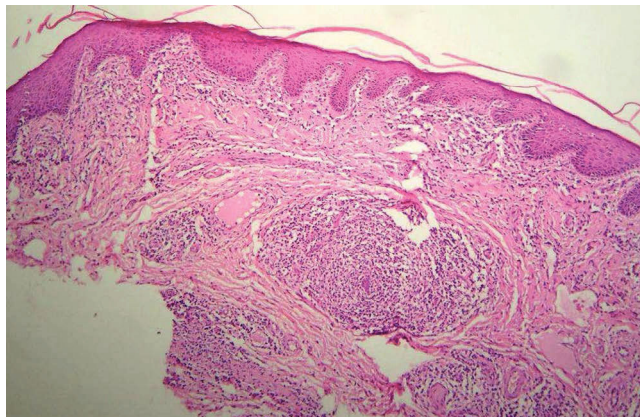

FIGURE 3: Histologic findings for the lesion. Hyperkeratosis and irregular acanthosis in the epidermis, along with swollen superficial and deep vessels surrounded by a dense inflammatory reaction of lymphocytes, plasma cells and epithelioid cells. (Hematoxylin & eosin, X10)

DISCUSSION

Among the main differential diagnosis of a cord-like lesion on the penis, we highlight penile Mondor's disease (MD) and penile sclerosing lymphangitis (PSL). MD was described in 1939 and is characterized by a superficial thrombosis of the thoracoepigastric region. In 1955, it was seen on the penis and called thrombosis of the dorsal vein of the penis.¹ Penile MD is relatively rare, has a low

morbidly and spontaneous resolution. It affects teenagers or young adults and the diagnosis is clinical.² It presents as a cord-like lesion that can extend over the dorsum of the penis and be accompanied by pain.³ Doppler is useful, especially in atypical cases that involve other superficial veins, such as the circumflex vein of the penis.⁴ According to the histology, MD can present with 4 phases: thrombus formation, thrombus organization, recanalization and thick-walled fibrosis. It is mainly associated to traumas, sexual intercourse or vigorous physical exercises, use of vacuum devices or rings for the compression of the base of the penis.⁵ Another disease that has similar manifestations is penile sclerosing lymphangitis (PSL), that occurs in sexually active males between 20 and 40 years of age, with subtle onset after vigorous sexual intercourse.⁶ In one case, the histopathology revealed thrombosis of a lymphatic vessel, being the lymph stasis responsible for the clinical picture.⁷ There is no consensus regarding the differentiation between MD and PSL. Some authors suggest that they are the same condition.⁸ The case reported has a similar clinical picture to both, however, Doppler examination and the histology are different - there was no involvement of small veins, small arteries or lymphatic vessels. The histology was suggestive of secondary syphilis, secondary syphilis. A positive treponemal test (FTA-Abs) and VDRL 1:32 confirmed the diagnosis of early syphilis. The patient was treated with penicillin benzathine - 2, 400,000 UI and a complete cure was observed. □

Abstract: We present a case of a penile lesion with a clinical appearance similar to Mondor penile disease (thrombosis of the dorsal vein of the penis) or penile sclerosing lymphangitis. Laboratory evaluation, however, showed a solid lesion, with no vascular component to Doppler ultrasonography and no treponema to immunohistochemistry. Histological and serological tests were compatible with secondary syphilis. The authors reinforce the need for the inclusion of syphilis in the differential diagnosis of penile cord injuries.

Keywords: Clinical evolution; Genitalia, male; Repertory: male genitalia section; Syphilis

REFERENCES

- Walsh JC, Poimboeuf S, Garvin DS. A common presentation to an uncommon disease. Penile Mondor's disease: a case report and literature review. *Int Med Case Rep J.* 2014;7:155-7.
- Al-Mwalad M, Loertzer H, Wicht A, Fornara P. Subcutaneous penile vein thrombosis (Penile Mondor's Disease): pathogenesis, diagnosis, and therapy. *Urology.* 2006;67:586-8.
- Gharpuray MB, Tolat SN. Nonvenereal sclerosing lymphangitis of the penis. *Cutis.* 1991;47:421-2.
- Arora R, Sonthalia S, Gera T, Sarkar R. Atypical penile Mondor's disease - involvement of the circumflex vein. *Int J STD AIDS.* 2015;26:360-3.
- Boscolo-Berto R, Raduazzo DI. Penile Mondor's disease: Long-term functional follow-up. *Urol J.* 2012;9:525-6.
- Babu AK, Krishnan P, Andezuth DD. Sclerosing lymphangitis of penis- literature review and report of 2 cases. *Dermatol Online J.* 2014;20. pii: 13030/qt7gq9h1v9.
- Marsch WC, Stüttgen G. Sclerosing lymphangitis of the penis: a lymphangiofibrosis thrombotica occlusiva. *Br J Dermatol.* 1981;104:687-95.
- Barseló ER, Antonio J, Martín P, Gomez MC, Luis J, Baños G, et al. Enfermedad de Mondor versus Linfangitis Esclerosante de pene. *Arch Esp Uro.* 2008;7:837-40

How to cite this article: Sardinha JCG, Ramos MC, Schettini APM, Talhari S. Case for diagnosis. Atypical genital lesion. *An Bras Dermatol.* 2018;93(1):143-4.