

Papular acantholytic dyskeratosis of the perianal region in a young woman[☆]



Dear Editor,

Papular Acantholytic Dyskeratosis (PAD) is an uncommon, chronic and recurrent dermatosis of unknown etiology, considered a possible variant of Hailey-Hailey Disease (HHD).¹⁻⁴

We present a 25-year-old woman with an 18-month history of intense itch associated with perianal papules; previously diagnosed with condylomas treated with emollients, imiquimod 5% cream, and trichloroacetic acid without improvement. She denied a history of venereal disease or sexual risk behaviors and also reported that her father, paternal grandmother, and uncles, had been diagnosed with HHD (Fig. 1).

Physical examination showed multiple grayish-white, keratotic papules in the perianal area (Fig. 2). There were no similar lesions in other body regions, mucous membranes, or nail affectation.

A 2-mm punch biopsy revealed hyperkeratosis, hypergranulosis, prominent dyskeratosis, acantholysis, and suprabasal clefts (Fig. 3). Correlating her family history and clinicopathological findings, a diagnosis of PAD was made. Topical treatment with tacrolimus 0.1% daily provided itching relief, with clinical persistence of the papules.

PAD of the genitocrural area is most frequent in young women. Clinical findings are characterized by multiple pruritic grayish, whitish, or erythematous verrucous papules that can be solitary or coalesce in plaques. Papules are usually located on warm moist areas such as the perineum, penis, scrotum, vulva, and perianal or inguinal folds.^{1,5} Most lesions are asymptomatic, but some could be painful or itchy as in this case.¹

Histology shows hyperkeratosis, focal parakeratosis, acantholytic and dyskeratotic cells in the mid and lower epidermis.⁴ The main histological differential diagnoses are HHD, warty dyskeratoma, and Darier Disease (DD) as they share similar histopathological features included in the spectrum of focal acantholytic dyskeratoses.^{1,4,5} These patterns must be correlated with the patient's clinical findings and family history in order to ascertain a PAD diagnosis.

HHD is a rare, autosomal dominant inherited genodermatosis, with complete penetrance but variable expressivity.³ It is caused by mutation of the ATP2C1 gene (3q21) that codes for the Secretory Pathway Ca²⁺ ATPase type 1 pump (SPCA1).⁵ The non-functional pump gives rise to calcium dysfunction, impairing the correct protein synthesis necessary for desmosome formation, resulting in a keratinocyte adhesion defect.² It is suggested that PAD could be a result of a segmental mosaic mutation of ATP2C1 gene, being a localized atypical variant of HHD.³⁻⁵ Most cases appear to be sporadic, and there are very few reported PAD cases with HHD family history. This disease remains to be fully elucidated and there's still uncertainty about if it corresponds to an individual entity.⁵

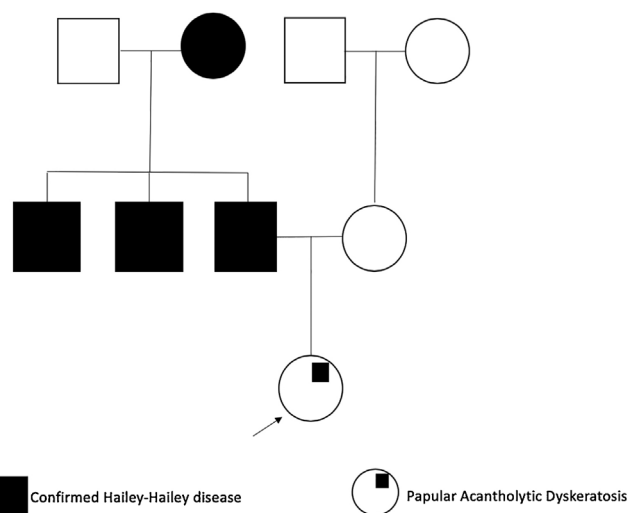

Figure 1 Family pedigree showing patient relatives with HHD confirmed diagnosis.

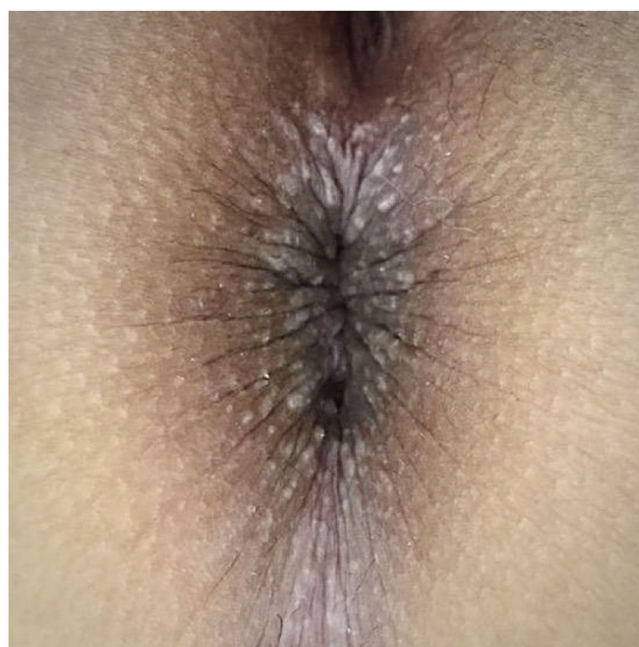

Figure 2 Multiple grayish-white, keratotic papules in the perianal area and perineum.

There are various treatment options for PAD including tetracyclines, cryotherapy, systemic and topical retinoids, topical tacrolimus and steroids, CO₂ laser ablation, or surgical removal.^{3,5} It's important to consider that the lesions tend to persist for years or can recur after treatment.³

Genital dermatoses are frequently focused on as sexually transmitted diseases, especially in young sexually active individuals. PAD diagnosis is challenging, and lesions may be sometimes difficult to distinguish from anogenital warts. This case highlights the importance of knowing about this disease, reducing misdiagnosis, and avoiding unnecessary interventions that could affect the patient's quality of life.

[☆] Study conducted at the E.S.E. Hospital Universitario Centro Dermatológico Federico Lleras Acosta. Bogota, D.C., Colombia.

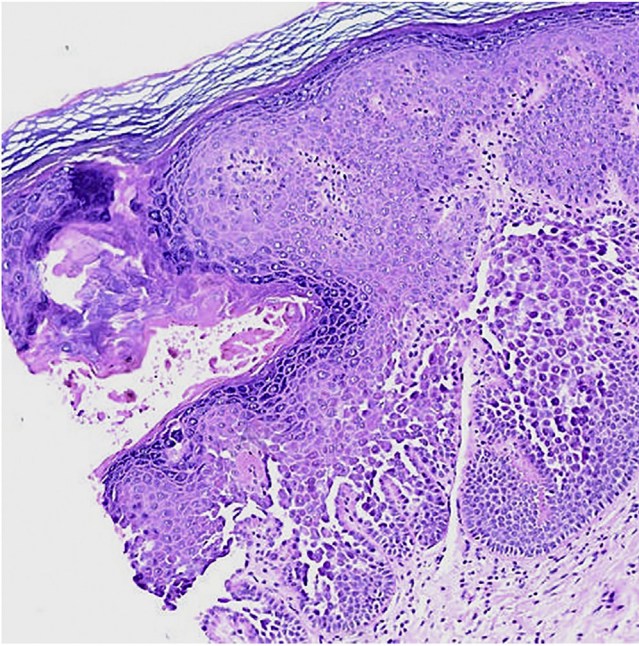

Figure 3 Histopathological findings. Area of dyskeratosis, acantholysis and suprabasal clefts (Hematoxylin & eosin, $\times 20$).

Financial support

None declared.

Authors' contributions

Laura Trujillo Ramirez: Drafting and editing of the manuscript; conception and planning of the study; intellectual participation in the propaedeutic and/or therapeutic conduct of the studied cases; participation in study design; critical review of the literature; critical review of the manuscript.

Camilo Andres Morales Cardona: Drafting and editing of the manuscript; conception and planning of the study; intellectual participation in the propaedeutic and/or therapeutic conduct of the studied cases; participation in study design; critical review of the literature; critical review of the manuscript.


Juan Carlos Hiromi Lopez Takegami: Drafting and editing of the manuscript; conception and planning of the study; intellectual participation in the propaedeutic and/or therapeutic conduct of the studied cases; participation in study design; critical review of the literature; critical review of the manuscript.

Conflicts of interest

None declared.

References

1. Díaz-Granados LM, Escobar C, Ospina JP. Lesiones pruriginosas en la vulva en una mujer 24 años. *Rev Asoc Colomb Dermatol.* 2015;23:153–5.
2. Yu WY, Ng E, Hale C, Hu S, Pomeranz MK. Papular acantholytic dyskeratosis of the vulva associated with familial Hailey-Hailey disease. *Clin Exp Dermatol.* 2016;41:628–31.
3. Lee HS, Kim YC. Papular acantholytic dyskeratosis of the inguinal area in a 49-year-old man. *Ann Dermatol.* 2017;29:363–4.
4. Ho J, Bhawan J. Mimickers of classic acantholytic diseases. *J Dermatol.* 2017;44:232–42.
5. Lipoff JB, Mudgil AV, Young S, Chu P, Cohen SR. Acantholytic dermatosis of the crural folds with ATP2C1 mutation is a possible variant of Hailey-Hailey disease. *J Cutan Med Surg.* 2009;13:151–4.

Laura Trujillo Ramirez  ^{a,b,*},
Camilo Andres Morales Cardona  ^{a,b},
Juan Carlos Hiromi Lopez Takegami  ^{a,b}

^a *Fundacion Universitaria Sanitas (Unisanitas), Bogotá, Colombia*

^b *E.S.E. Hospital Universitario Centro Dermatologico Federico Lleras Acosta, Bogotá, Colombia*

* Corresponding author.

E-mail: lauratramirez89@gmail.com (L. Trujillo Ramirez).

Received 3 December 2020; accepted 22 December 2020
Available online 19 July 2022

<https://doi.org/10.1016/j.abd.2020.12.017>

0365-0596/ © 2022 Sociedade Brasileira de Dermatologia.

Published by Elsevier España, S.L.U. This is an open access article under the CC BY license (<http://creativecommons.org/licenses/by/4.0/>).

Pemphigus vulgaris with exclusive manifestation in one of monozygotic twins: could environmental factors be involved? [☆]



Dear Editor,

Pemphigus vulgaris (PV) affects mainly the mucous membranes, through the production of autoantibodies against desmoglein (Dsg) 3. Anti-Dsg1 and anti-Dsg3 autoantibod-

ies are produced in the mucocutaneous form of the disease. The incidence of PV has been increasing in the northeastern region of the state of São Paulo, Brazil, an endemic region for pemphigus foliaceus (PF),¹ Susceptible/protective HLA alleles for PV,² agricultural activities, and, more recently, salivary proteins from insect bites³ have been described in association with PV.

Reports of monozygotic twins affected by PV are rare^{4,5} (Table 1). The present report describes the third case of monozygotic twin sisters, 43-years-old, of which only one developed PV. In September 2018, the twin with PV had multiple oral erosions (Fig. 1a). Direct Immunofluorescence (DIF) on the Tzanck smear showed fluorescence with anti-IgG on the keratinocytes cell membrane (Fig. 1b); the oral

[☆] Study conducted at the Department of Internal Medicine, Hospital das Clínicas, Faculty of Medicine, Universidade de São Paulo, São Paulo, SP, Brazil.