





References

1. Famá F, Cicciú M, Sindoni A, Scarfó P, Pollicino A, Giacobbe G, et al. Prevalence of ectopic breast tissue and tumor: a 20-year single center experience. *Clin Breast Cancer*. 2016;16:e107–12.
2. Hallam S, Aggarwal A, Predolac D, Cunnick G, Ashford R. Primary ectopic breast carcinoma in a supernumerary breast arising in the anterior chest wall: a case report and review of the literature. *J Surg Case Rep*. 2013;2013:rjt107.
3. Zhang S, Yu Y-H, Qu W, Zhang Y, Li J. Diagnosis and treatment of accessory breast cancer in 11 patients. *Oncol Lett*. 2015;10:1783–8.
4. Thasanabanchong P, Vongsaisuwon M. Unexpected presentation of accessory breast cancer presenting as a subcutaneous mass at costal ridge: a case report. *J Med Case Rep*. 2020;14:45.
5. Visconti G, Eltahir Y, van Ginkel RJ, Bart J, Werker PM. Approach and management of primary ectopic breast carcinoma in the axilla: where are we? A comprehensive historical literature review. *J Plastic Reconstruct Aesthetic Surg*. 2011;64:e1–11.

Ariane Sponchiado Assoni ^{a,*},
 Beatriz Baptista Abreu da Silva ^a,
 Aline Sponchiado Assoni ^b,
 Felipe Mauricio Soeiro Sampaio ^a

^a *Department of Dermatology, Hospital Federal de Bonsucesso, Rio de Janeiro, RJ, Brazil*

^b *Private practice, Porto Alegre, RS, Brazil*

Corresponding author.

E-mail: arianeassoni@icloud.com (A.S. Assoni).

Received 23 December 2020; accepted 7 February 2021;
 Available online 18 January 2023

<https://doi.org/10.1016/j.abd.2021.02.017>

0365-0596/ © 2022 Published by Elsevier España, S.L.U. on behalf of Sociedade Brasileira de Dermatologia. This is an open access article under the CC BY license (<http://creativecommons.org/licenses/by/4.0/>).

Spontaneous regression of Merkel cell carcinoma with positive detection of Merkel cell polyomavirus by PCR and immunohistochemistry[☆]



Dear Editor,

Merkel cell carcinoma (MCC) is a rare cutaneous neoplasm, characterized by the proliferation of anaplastic cells, with an aggressive clinical course. It is more frequently diagnosed in caucasian males after the seventh decade of life and in immunosuppressed individuals.¹

In 2008, Feng et al. observed the DNA of a new polyomavirus in 8 of 10 MCCs, named Merkel cell polyomavirus (MCPyV). The viral DNA was integrated into the DNA of the tumor cells in a clonal pattern, suggesting that the viral infection preceded the clonal expansion of these cells.²

A 76-year-old patient reported fast-growing nodules on the leg, with eight weeks of evolution. The physical examination showed a firm, erythematous, semispherical nodule measuring 4 cm on the left leg, surrounded by similar satellite lesions (Fig. 1A). These findings regressed considerably three weeks after a shave biopsy of the main lesion was performed (Fig. 1B).

Histopathological analysis showed a dermal tumor with extensive proliferation of small basophilic cells, with large, ovoid, hyperchromatic nucleoli and finely dispersed chromatin (Fig. 2A). Immunohistochemistry was positive for CK20, with a perinuclear, dot-like pattern, and chromogranin A (Fig. 2B,C), and negative for TTF-1 and CK7, confirming the diagnosis of MCC. MCPyV DNA was detected by PCR and the major viral T-antigen was detected by nuclear positivity in immunohistochemistry using CM2B mon-

oclonal antibody (Fig. 2D). Despite the observed partial regression, surgical excision was performed with wide margins, and there was no recurrence of the condition after two years of follow-up. Histopathology of the surgical specimen revealed residual neoplasia circumscribed by connective tissue strands and dermal fibrosis.

Although there is no standard protocol, the treatment is based on the excision with wide margins for localized or locoregional disease, with adjuvant radiotherapy for large tumors. When there are distant metastases, radiotherapy and adjuvant chemotherapy are combined.¹

The pathogenesis of MCC is considered multifactorial. Studies have reported a P53 mutation and high levels of bcl2 proto-oncogene expression in tumor cells, supporting rapid tumor expansion and growth.^{1,3}

Spontaneous regression of MCC is rare and was described in 1986, with fewer than 40 similar cases being reported since then. Regressions after biopsy or incomplete excision have also been described and may be due to the activation of the T-cell-mediated immune response after surgical trauma, although the exact mechanisms remain unknown.⁴

Unlike melanoma cases, the reported cases of MCC with spontaneous regression usually had a better prognosis and progressed to cure.⁵

The presence of MCPyV in MCC is thought to stimulate the triggering of an immune response against viral antigens and tumor cells.⁵ Considering the presence of MCPyV in the present report, it is postulated that viral antigen exposure after the biopsy may have triggered host immune activation and tumor regression.

In conclusion, the present report aims to draw attention to the rare possibility of spontaneous regression of MCC and its association with MCPyV.

Financial support

FUNADERM (*Fundo de Apoio à Dermatologia*) in 2019.

[☆] Study conducted at the Department of Pathology, Universidade Federal Fluminense, Rio de Janeiro, Brazil.

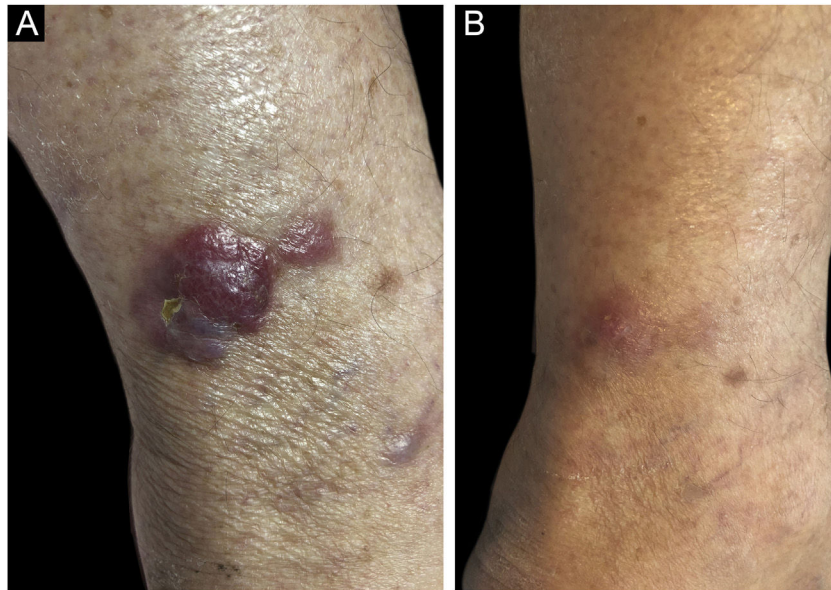

Figure 1 Tumor lesion on the left leg, before and after the shave biopsy. (A) A red, firm, 4-cm nodule on the left leg, with adjacent similar papules, before the shave biopsy. (B) Clinical aspect of tumor regression three weeks after the shave biopsy.

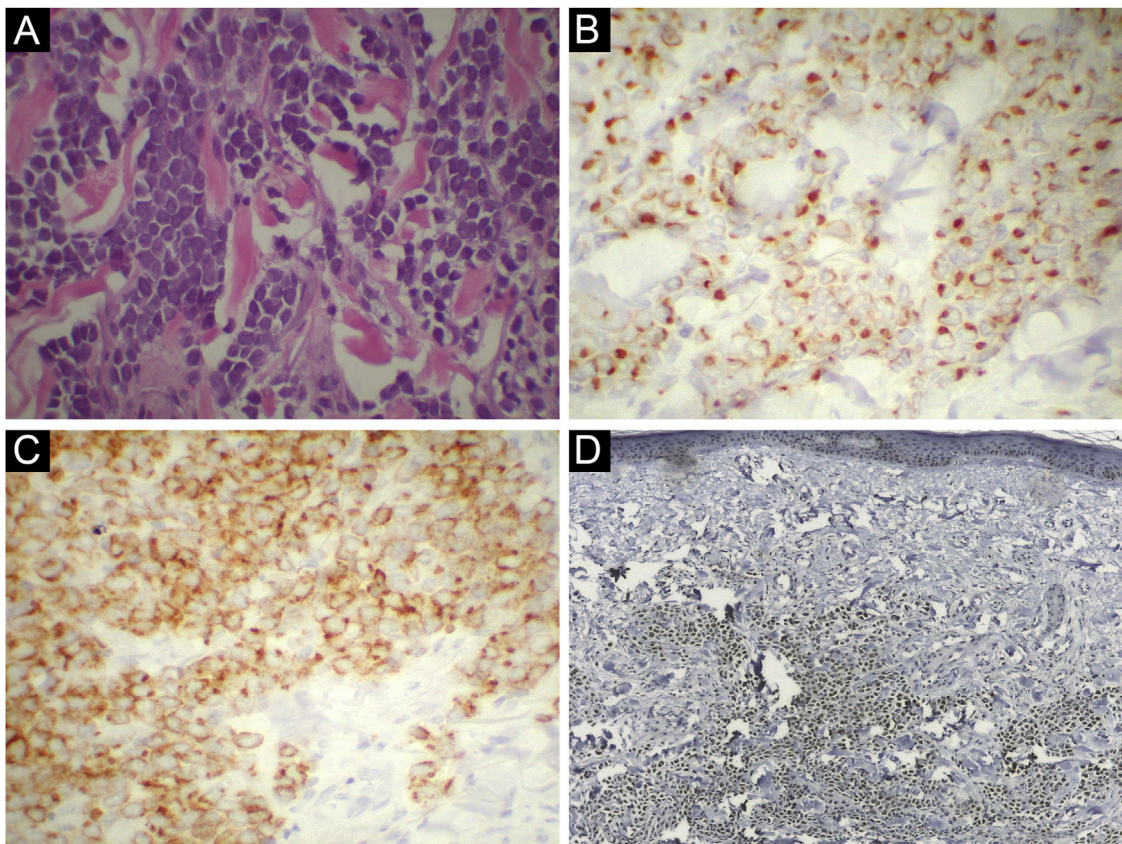

Figure 2 Histopathological and immunohistochemical staining. (A) Proliferation consisting of small basophilic cells, with large, ovoid, hyperchromatic nucleoli, and finely dispersed chromatin (Hematoxylin & eosin, $\times 400$). (B) Immunohistochemical reactivity for CK20 in a perinuclear dot-like pattern, $\times 400$. (C) Immunohistochemical reactivity for chromogranin A, $\times 400$. (D) Immunohistochemical nuclear reactivity for MCPyV (CM2B monoclonal antibody), $\times 40$.

Authors' contributions

Thiago Rubim Batista Bellott Nascimento: Design and planning of the study; drafting and editing of the manuscript; collection, analysis, and interpretation of data; intellectual participation in the propaedeutic and/or therapeutic conduct of the studied cases; critical review of the literature; critical review of the manuscript.

Flávio Barbosa Luz: Approval of the final version of the manuscript; effective participation in research orientation; critical review of the manuscript.

Rafael Brandão Varella: Approval of the final version of the manuscript; collection, analysis, and interpretation of data; critical review of the manuscript.

Mayra Carrijo Rochaël: Approval of the final version of the manuscript; effective participation in research orientation; critical review of the manuscript.

Conflicts of interest

None declared.

References

1. Wong HH, Wang J. Merkel cell carcinoma. *Arch Pathol Lab Med.* 2010;134:1711–6.
2. Feng H, Shuda M, Chang Y, Moore PS, et al. Clonal integration of a polyomavirus in human Merkel cell carcinoma. *Science.* 2008;319:1096–100.

3. Becker JC, Kauczok CS, Ugurel S, Eib S, Bröcker EB, Houben R. Merkel cell carcinoma: molecular pathogenesis, clinical features and therapy. *J Dtsch Dermatol Ges.* 2008;6:709–19.
4. Pang C, Sharma D, Sankar T. Spontaneous regression of Merkel cell carcinoma: A case report and review of the literature. *Int J Surg Case Rep.* 2015;7:104–8.
5. Walsh NM. Complete spontaneous regression of Merkel cell carcinoma (1986–2016): a 30-year perspective. *J Cutan Pathol.* 2016;43:1150–4.

Thiago Rubim Bellott ^{a,*}, Flávio Barbosa Luz ^b, Rafael Brandão Varella ^c, Mayra Carrijo Rochaël ^a

^a *Department of Pathology, Universidade Federal Fluminense, Niterói, RJ, Brazil*

^b *Department of Dermatology, Universidade Federal Fluminense, Niterói, RJ, Brazil*

^c *Department of Microbiology and Parasitology, Universidade Federal Fluminense, Niterói, RJ, Brazil*

Corresponding author.

E-mail: thiagogorbnn@gmail.com (T.R. Bellott).

Received 5 March 2021; accepted 20 April 2021; Available online 9 December 2022

<https://doi.org/10.1016/j.abd.2021.04.018>

0365-0596/ © 2022 Sociedade Brasileira de Dermatologia.

Published by Elsevier España, S.L.U. This is an open access article under the CC BY license (<http://creativecommons.org/licenses/by/4.0/>).

Successfully treatment of penile vitiligo patches and their sexual dysfunction consequences, by suction blister epidermal grafting[☆]



Dear Editor,

Vitiligo is a common pigmentary disease with many psychosocial consequences such as sexual dysfunction (SD). In the treatment of refractory vitiligo such as vitiligo lesions in glabrous areas, medical treatment is disappointing. In recent years' surgical interventions such as autologous non-cultured melanocyte grafting (ANCMG) and suction blister epidermal grafting (SBEG) were developed for the treatment of stable vitiligo.^{1,2} But vitiligo patches on problematic-to-treat areas, such as male genital even with this method may be with poor outcomes.^{2,3}

A 32-year-old male was presented with depigmented patches located on the glans penis and associated SD from 58 and 32 months ago respectively. Laboratory examination, including thyroid, showed no abnormal findings. The patient was married 6 years ago, but 28 months later suffered from SD, because he and his wife feared that vitiligo was contagious. He had been subjected to multiple treat-

ments including ANCMG by dermatology and Sexual Disorder Center (SDC) but had no appropriate treatment response. New lesions had not developed in the last 12 months.

We suggested SBEG because of problematic-to-treat areas and not responding to previous treatment. Firstly, anesthetized depigmented patches were abraded. The anterolateral of the leg consider a donor site and used funnel cylinder technique³ is in order to harvest grafts. The harvested blister was detached; was then located over the recipient site.

We recommended partial bed rest for 7 days, being very careful when using the toilet, and avoidance of situations that induce penile erection. Complete repigmentation was achieved without any complication after 3 months (Figs. 1–3).

For the management of SD, we referred the patient to SDC. After 12 months, he presented with persistent repigmentation, improvement of SD and pregnancy of his wife.

Sukan and co-workers⁴ demonstrated that chronic skin diseases such as vitiligo have undesirable influences on sexual activity. But other studies showed the presence or absence of genital vitiligo patches had not different effects on sexual functions.⁵

It seems in our patient, SD was consequence of vitiligo, because of was absent of no abnormality finding throughout evaluations at SDC and was induced SD prior to vitiligo.

In limited studies with a few cases of genital vitiligo, that were treated by ANCMG, poor to good repigmentation outcome was obtained.^{1,3}

[☆] Study conducted at the Hajdaie Dermatology Clinic, Kerman-shah, Iran.